

Life-Threatening Pneumopathy and *U urealyticum* in a STAT3-Deficient Hyper-IgE Syndrome Patient

Guillaume Deverrière, MD,^a Ludovic Lemée, Pharm D, PhD,^{b,c} Steven Grangé, MD,^d Sophie Boyer, Pharm D, PhD,^b Capucine Picard, MD, PhD,^{e,f,g} Alain Fischer, MD, PhD,^{f,g,h,i} Christophe Marguet, MD, PhD^{a,c}

A deficiency in signal transducer and activator of transcription 3 (STAT3) is responsible for autosomal dominant hyperimmunoglobulin E syndrome, an immunodeficiency syndrome causing *Staphylococcus aureus*, *Streptococcus pneumoniae*, *Haemophilus influenzae*, and, rarely, *Pseudomonas aeruginosa* and *Aspergillus sp* infections. Currently, intracellular pathogens are not targeted in the management of severe infections. The pathophysiologic mechanism of hyperimmunoglobulin E syndrome immunodeficiency has recently been linked to a disorder in the T helper 17 pathway and disruption of the interleukin -23/interleukin-17 axis. We report an unusual case of severe pleuropneumopathy by *Ureaplasma urealyticum* in a teenage girl with STAT3-deficient hyperimmunoglobulin E syndrome (STAT3 HIES). A previous case of severe lung infection by *Mycoplasma pneumoniae* has already been described in a STAT3-deficient patient, but *U urealyticum* has never been reported in patients with STAT3 HIES. After a review of the literature, it seems that the specific immunodeficiency pathway of STAT3 HIES exposes STAT3 HIES patients to *Ureaplasma* lung infections because the pathophysiology of STAT3 HIES and *Ureaplasma* is based on STAT3 and T helper 17 cells.

CASE REPORT

A deficiency in signal transducer and activator of transcription 3 (STAT3) is responsible for autosomal dominant hyperimmunoglobulin E syndrome (AD-HIES), a rare and complex primary cellular immune disorder linked to a mutation (Online Mendelian Inheritance in Man No. 147060) in the gene encoding for the transduction signal STAT3. STAT3-deficient HIES (STAT3 HIES) patients are characterized by high serum immunoglobulin E levels and, typically, lung and skin infections.¹⁻³ The pathogens that cause lower respiratory tract infections are mostly *Staphylococcus aureus*, *Haemophilus influenzae*, and *Streptococcus pneumoniae*, but *Aspergillus* and

Pseudomonas aeruginosa are also involved in patients with damage from lung infections.^{1,3,4} Lung infections might result in pneumatocele and are reported as the main risk factors for worsened outcome as well as the first cause of death.⁴

Ureaplasma urealyticum is known to cause lung damage in preterm newborns.⁵ *U urealyticum* has been reported on rare occasions in immune-compromised or HIV-positive patients, but never in STAT3 HIES patients.^{1,3,4} We report the case of a 17-year-old female referenced in the French national cohort of immune defects as having a molecularly proven STAT3 deficiency,¹ who experienced a life-threatening pleuropneumopathy caused by *U urealyticum*.

abstract

Departments of ^aPediatric Respiratory and Allergy Diseases and ^dMedical Intensive Care and ^bLaboratory of Bacteriology, Rouen University Charles Nicolle Hospital, Rouen, France; ^cGroupe de Recherche sur les Antimicrobiens et les Micro-Organismes, Institute for Research and Innovation in Biomedicine, Rouen University, Rouen, France; ^eStudy Center for Primary Immunodeficiencies, ^fINSERM UMR 1163 Institut Imagine, ^gCentre de Référence des Déficiences Immunitaires Héritables and ^hPediatric Immunology-Hematology Unit, Necker-Enfants Malades Hospital, Paris, France; and ⁱCollège de France, Paris, France

Dr Deverrière drafted the initial manuscript; Drs Lemée and Boyer carried out infection analysis and reviewed and revised the manuscript; Dr Grangé performed medical intensive care, carried out analysis of medical data, and reviewed and revised the manuscript; Dr Picard carried out genetic analysis and reviewed and revised the manuscript; Dr Fischer carried out immunologic analysis, diagnosis, and treatment and reviewed and revised the manuscript; Dr Marguet performed pneumological and medical care, carried out analysis of immunology data, and reviewed and revised the manuscript; and all authors have approved the final manuscript as submitted and agree to be accountable for all aspects of the work. This work was presented in part at the French Paediatric Pulmonology and Allergology Society Congress; November 15, 2013; Paris, France.

DOI: 10.1542/peds.2016-0845

Accepted for publication Nov 30, 2016

Address correspondence to Guillaume Deverrière, MD, Department of Medical Pediatrics, Rouen University Hospital, 1 Rue de Germont, 76031 Rouen Cedex, France. E-mail: guillaume.deverriere@chu-rouen.fr

To cite: Deverrière G, Lemée L, Grangé S, et al. Life-Threatening Pneumopathy and in a STAT3-deficient Hyper-IgE Syndrome Patient. *Pediatrics*. 2017;139(6):e20160845

AD-HIES was suspected in our patient at age 5 years because she required surgery for a large nonmalformative bulla of the middle lobe. A review of her medical history found repeated lung infections, and periinfectious, noneczematous skin lesions, food polyallergy, total immunoglobulin E levels >1000 kUI/L, and moderate asthma with chronic reversible obstructive syndrome. A broad nasal bridge and rough facial skin characterized her facial morphology.¹ The diagnosis was confirmed at 9 years of age on finding a heterozygous missense mutation in the 22nd exon of STAT3 (T708N).^{1,2} The treatment administered comprised inhaled corticosteroids and a long-acting β agonist for asthma, food avoidance and antihistaminic drugs for allergies, and several courses of oral antibiotics for lung infections. Additional recurrent severe acne occurred with β -lactams and macrolides, and this adverse effect limited the use of those antibiotics. Prophylactic administration of cotrimoxazole, itraconazole, and weekly subcutaneous γ globulin injections allowed control of recurrent infections. Unfortunately, therapeutic adherence weakened at age 14 years leading to noncompliance and irregular follow-up.

At 17 years of age, the patient presented with an episodic fever and productive cough. At that time, compliance was poor and follow-up irregular. This condition lasted for 2 months, despite 2 courses of amoxicillin/clavulanate. Due to increasing fatigue, she subsequently presented to our tertiary care center. A chest radiograph displayed a middle lobe consolidation, and only a multisensitive form of *S pneumoniae* grew in the sputum analysis. Given the infectious epidemiology of STAT3-deficient patients and the lack of other pathogens in our patient, she was administered a 6-day course of intravenous (IV) ceftriaxone at

home. She was hospitalized the day after her home treatment, due to persistent fever, marked fatigue, dyspnea, extension of the left upper lobe consolidation, and atelectasis of the left lower lobe. She improved with a 10-day course of IV aminoglycoside and clindamycin and was discharged. The patient's fever relapsed 3 days later and she had severe fatigue, respiratory distress, and inflammatory syndrome (C-reactive protein: 190 mg/L). She was admitted to ICU and underwent noninvasive ventilation. Extended investigations were performed with bronchoscopy and bronchoalveolar lavage (BAL), microbial research by growth cultures, molecular biology and serology, and a broad immunity assessment. A computed tomography scan showed multiple atelectasis of the left lung and preexistent bronchiectasis. Based on STAT3 HIES and the lack of an identified pathogen, probabilistic treatments against other germs that may be found in patients with bronchiectasis, such as *S aureus*, *Pseudomonas*, and *Aspergillus*, were started. A pleural empyema occurred 1 month later in spite of several courses of anti-infectious treatments. Routine cultures and polymerase chain reaction (PCR) were negative for *Mycoplasma pneumoniae*, *Chlamydia pneumoniae*, and *S pneumoniae*. The 16S ribosomal RNA sequencing from the BAL and pleural sample revealed the sole presence of *U urealyticum*. This was additionally confirmed by the pleural effusion culture with a positive growth of *U urealyticum* (> 10⁴ colony-forming unit/mL). Unfortunately, an antibiogram was not achieved. The patient's personal history confirmed an act of unprotected oral sexual intercourse a few weeks before the onset of symptoms. All other tests for sexually transmitted infections were negative. Our patient's outcome greatly improved early on in the 14-day course of spiramycin, and she was rapidly weaned from

mechanical ventilation. Apyrexia was obtained and her C-reactive protein level rapidly decreased. However, since that time, our patient has undergone an alteration in maximal expiratory flows and has a remaining pneumatocele formation in the left upper lobe.

Screening for *U urealyticum* is challenging because culture and PCR are not routinely performed, and the ubiquity of this pathogen complicates the interpretation of serology tests.⁶ Even though a recent study suggests that *U urealyticum* is underestimated in children with chronic respiratory disease, with a prevalence of 2.8% in 319 pediatric BAL samples, it has never been reported in STAT3 HIES cohorts.^{1,4,5} Conversely, this pathogen causes lower respiratory tract infections in neonates, data that is in accordance with the fact that *U urealyticum* preferentially colonizes the distal urinary tract.^{5,6} In our patient, the mode of contamination was finally explained by an act of unprotected oral intercourse.

S pneumoniae is well recognized as a causal infectious agent in up to 24% of lower respiratory tract infections in STAT3 HIES patients.¹ Indeed, because *S pneumoniae* was the only pathogen initially identified in our patient's sputum culture, we administered appropriate antibiotics and observed a transient improvement. Thereafter, a 16S ribosomal RNA test was performed that detected *U urealyticum* and confirmed the eradication of *S pneumoniae*. These test results argued for a coinfection involving both *U urealyticum* and *S pneumoniae*. Similar coinfections involving *M pneumoniae* have already been reported in the ICU.⁷

Our patient's delayed clinical attendance and subsequent delay in treatment might also have enhanced the severity of her infection. Such delay was closely linked to her psychological status and her reluctance to consult.

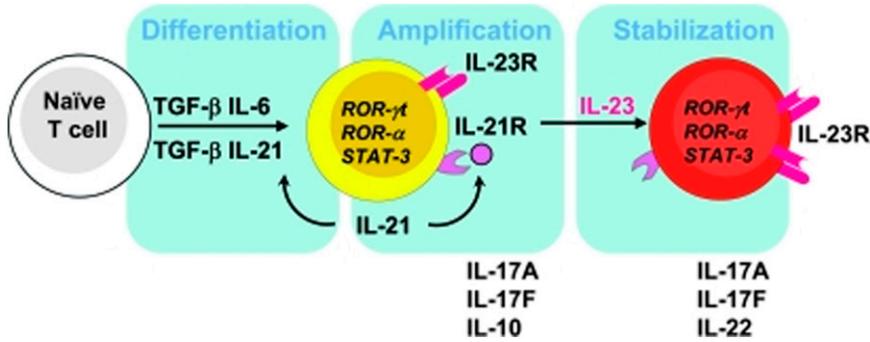

FIGURE 1
 Generation of Th17 cells: Transforming growth factor β and IL-6 initiate Th17 differentiation. Th17 cells produce IL-21, which amplifies Th17 generation and induces expression of IL-23 receptor. IL-23 stabilizes the Th17 phenotype by secreting IL-17A, IL-17F, and IL-22 and helping Th17 cells to acquire effector functions. IL-6, IL-21, and IL-23 signal through STAT-3.⁸ R, receptor.

Nevertheless, the uncommon severity of our patient's infection might be explained by her particular immunologic condition. The pathophysiologic mechanism of STAT3-deficiency has recently been linked to a disorder in the T helper (Th) 17 pathway.^{1-3,9,10} Indeed, STAT3 mutation, through a disruption in the interleukin (IL)-23/IL-17 axis (Fig 1), provokes a circulating defect in Th17 cells and a resulting deficit in IL-17 production, which has already been described in STAT3-deficient patients.^{1,3,8-10} This disruption alters epithelial immune responses and neutrophil recruitment in the lungs and skin, making patients highly vulnerable to lung and skin infections.^{1,3} Interestingly, recent studies have

shown that the IL-23/IL-17 axis pathway is involved in the host defense against the mycoplasma species, which *Urealyticum* belongs to.^{11,12} Even though more data are still required, some works suggest the implication of Th17 cells in host defenses against intracellular pathogens.^{8,13,14}

Although macrolides are easily recommended as the second-line treatment of acute pneumonia, our patient was not given them because she had previously developed severe acne with this class of antibiotics and because *M pneumoniae* and *C pneumoniae* PCR and serologies were repeatedly negative. Spiramycin was administered after taking into account the patient's history of

reaction to macrolides and the need for IV administration due to her clinical condition.

Although we cannot entirely prove it, the specific immunodeficiency pathway of STAT3 seems to expose STAT3-deficient patients to *Ureaplasma* lung infections because the pathophysiology of AD-HIES and of *Ureaplasma* is based on STAT3 and Th17 cells. Coverage of atypical pathogens, such as *Mycoplasma* and *Ureaplasma*, should be considered empirical therapy when dealing with infections in individuals with HIES.

ACKNOWLEDGMENT

We thank Nikki Sabourin-Gibbs (Rouen University Hospital) for editing the manuscript.

ABBREVIATIONS

- AD-HIES: autosomal dominant hyperimmunoglobulin E syndrome
- BAL: bronchoalveolar lavage
- IL: interleukin
- IV: intravenous
- PCR: polymerase chain reaction
- STAT3: signal transducer and activator of transcription 3
- STAT3 HIES: STAT3-deficient HIES
- Th: T helper

REFERENCES

1. Chandresris M-O, Melki I, Natividad A, et al. Autosomal dominant STAT3 deficiency and hyper-IgE syndrome: molecular, cellular, and clinical features from a French national survey. *Medicine (Baltimore)*. 2012;91(4):e1-e19
2. Woellner C, Gertz EM, Schäffer AA, et al. Mutations in STAT3 and diagnostic guidelines for hyper-IgE syndrome. *J Allergy Clin Immunol*. 2010;125(2):424-432.e8
3. Minegishi Y, Saito M, Nagasawa M, et al. Molecular explanation for the contradiction between systemic Th17 defect and localized bacterial infection in hyper-IgE syndrome. *J Exp Med*. 2009;206(6):1291-1301
4. Freeman AF, Kleiner DE, Nadiminti H, et al. Causes of death in hyper-IgE syndrome. *J Allergy Clin Immunol*. 2007;119(5):1234-1240
5. Patel KK, Salva PS, Webley WC. Colonization of paediatric lower

- respiratory tract with genital Mycoplasma species. *Respirology*. 2011;16(7):1081–1087
6. Waites KB, Katz B, Schelonka RL. Mycoplasmas and ureaplasmas as neonatal pathogens. *Clin Microbiol Rev*. 2005;18(4):757–789
 7. Cillóniz C, Ewig S, Ferrer M, et al. Community-acquired polymicrobial pneumonia in the intensive care unit: aetiology and prognosis. *Crit Care*. 2011;15(5):R209
 8. Awasthi A, Kuchroo VK. Th17 cells: from precursors to players in inflammation and infection. *Int Immunol*. 2009;21(5):489–498
 9. Renner ED, Rylaarsdam S, Anover-Sombke S, et al. Novel signal transducer and activator of transcription 3 (STAT3) mutations, reduced T(H)17 cell numbers, and variably defective STAT3 phosphorylation in hyper-IgE syndrome. *J Allergy Clin Immunol*. 2008;122(1):181–187
 10. Ochs HD, Oukka M, Torgerson TR. TH17 cells and regulatory T cells in primary immunodeficiency diseases. *J Allergy Clin Immunol*. 2009;123(5):977–983, quiz 984–985
 11. Wu Q, Martin RJ, Rino JG, Breed R, Torres RM, Chu HW. IL-23-dependent IL-17 production is essential in neutrophil recruitment and activity in mouse lung defense against respiratory Mycoplasma pneumoniae infection. *Microbes Infect*. 2007;9(1):78–86
 12. Truchetet M-E, Beven L, Renaudin H, et al. Potential role of Mycoplasma hominis in interleukin (IL)-17-producing CD4+ T-cell generation via induction of IL-23 secretion by human dendritic cells. *J Infect Dis*. 2011;204(11):1796–1805
 13. Peck A, Mellins ED. Precarious balance: Th17 cells in host defense. *Infect Immun*. 2010;78(1):32–38
 14. Iwakura Y, Nakae S, Saijo S, Ishigame H. The roles of IL-17A in inflammatory immune responses and host defense against pathogens. *Immunol Rev*. 2008;226(1):57–79

Life-Threatening Pneumopathy and *U urealyticum* in a STAT3-Deficient Hyper-IgE Syndrome Patient

Guillaume Deverrière, Ludovic Lemée, Steven Grangé, Sophie Boyer, Capucine Picard, Alain Fischer and Christophe Marguet

Pediatrics 2017;139;

DOI: 10.1542/peds.2016-0845 originally published online May 17, 2017;

Updated Information & Services

including high resolution figures, can be found at:
<http://pediatrics.aappublications.org/content/139/6/e20160845>

References

This article cites 14 articles, 3 of which you can access for free at:
<http://pediatrics.aappublications.org/content/139/6/e20160845#BIBL>

Subspecialty Collections

This article, along with others on similar topics, appears in the following collection(s):
Pulmonology
http://www.aappublications.org/cgi/collection/pulmonology_sub
Allergy/Immunology
http://www.aappublications.org/cgi/collection/allergy:immunology_sub
Immunologic Disorders
http://www.aappublications.org/cgi/collection/immunologic_disorders_sub

Permissions & Licensing

Information about reproducing this article in parts (figures, tables) or in its entirety can be found online at:
<http://www.aappublications.org/site/misc/Permissions.xhtml>

Reprints

Information about ordering reprints can be found online:
<http://www.aappublications.org/site/misc/reprints.xhtml>

American Academy of Pediatrics

DEDICATED TO THE HEALTH OF ALL CHILDREN™



PEDIATRICS®

OFFICIAL JOURNAL OF THE AMERICAN ACADEMY OF PEDIATRICS

Life-Threatening Pneumopathy and *U urealyticum* in a STAT3-Deficient Hyper-IgE Syndrome Patient

Guillaume Deverrière, Ludovic Lemée, Steven Grangé, Sophie Boyer, Capucine Picard, Alain Fischer and Christophe Marguet

Pediatrics 2017;139;

DOI: 10.1542/peds.2016-0845 originally published online May 17, 2017;

The online version of this article, along with updated information and services, is located on the World Wide Web at:

<http://pediatrics.aappublications.org/content/139/6/e20160845>

Pediatrics is the official journal of the American Academy of Pediatrics. A monthly publication, it has been published continuously since 1948. Pediatrics is owned, published, and trademarked by the American Academy of Pediatrics, 141 Northwest Point Boulevard, Elk Grove Village, Illinois, 60007. Copyright © 2017 by the American Academy of Pediatrics. All rights reserved. Print ISSN: 1073-0397.

American Academy of Pediatrics

DEDICATED TO THE HEALTH OF ALL CHILDREN™

