

Late Vascular Occlusion of Central Lines in Pediatric Malignancies

Judith A. Wilimas, MD*; Melissa Hudson, MD*; Baskar Rao, MD†; Xiaolong Luo, PhD§; Lennie Lott, PNP*; and Sue C. Kaste, DO||

ABSTRACT. *Objective.* To determine whether thrombi or vascular occlusion represent a late complication persisting several years after removal of central venous lines (CVLs) in children and adolescents treated for childhood cancer.

Methods. Children whose treatment for malignancy included placement of a CVL that had been removed at least 2 months previously were studied during scheduled follow-up that included contrast-enhanced computed tomography. Spiral volume acquisition was used to obtain 3-mm images from the chest apices through the right hilum, and three-dimensional reconstruction of angiograms was performed. Thrombosis/occlusion was defined as narrowing, obstruction, or filling defect of the deep venous system, with or without the formation of collateral veins. Charts were reviewed to document patient characteristics, previous CVL complications, administration of hyperalimentation, use of urokinase, and family history of venous thrombosis.

Results. Twenty-three patients treated for solid tumors and 2 treated for B-cell acute lymphocytic leukemia or lymphoma were studied. Lines had been in place from 0.2 to 36 months (median, 7.4) and were removed at 2.3 to 121.8 months (median, 32.5) before study. Nine patients received hyperalimentation for periods ranging from 2 to 38 weeks (median, 12). Four patients had required urokinase instillations, and one developed superior vena cava syndrome; 4 had a CVL-related infection (two superficial and two *Candida* line infections). Occlusion was seen on computed tomography angiograms in 3 of the 25 patients (12%; 95% confidence interval: 4.5–31%). One of the patients with occlusion had superior vena cava syndrome; none had a family history of thrombosis, use of a double lumen CVL, or multiple instillations of urokinase.

Conclusions. Persistent asymptomatic vascular occlusion does occur as a late complication of CVL placement for treatment of childhood malignancies, although the frequency appears low among patients treated primarily for solid tumors. Prospective studies of large numbers of patients with a broader spectrum of diagnoses are necessary to define the incidence of and risk factors for this complication and to assess the need for prevention with anticoagulation or other therapy. Pediatricians caring for patients with a history of cancer and CVLs should be aware that these patients may have persistent vascular occlusion that could predispose them to recurrent thrombosis or postphlebotic syndrome. *Pediatrics* 1998; 101(2). URL: <http://www.pediatrics.org/cgi/content/>

full/101/2/e7; thrombosis, central venous lines, late effects, malignancies.

ABBREVIATIONS. CVL, central venous line; DVT, deep-vein thrombosis; CT, computed tomography; TPN, total parenteral nutrition.

Central venous lines (CVLs) are used routinely to facilitate the administration of chemotherapy, blood products, antibiotics, and parenteral nutrition in children and adolescents requiring prolonged venous access for the treatment of cancer and other illnesses. These devices simplify treatment delivery and enhance patients' quality of life during therapy, but they are not without risks. The most common and potentially severe acute sequelae are infection and thrombosis.¹ Of interest, a registry study designed to determine the incidence and characteristics of deep-vein thrombosis (DVT) among children in the general population identified the use of CVLs as the single most important predisposing factor for DVT.²

Acute thrombosis of CVLs usually becomes evident by the inability to draw blood from or infuse products into the line, although there are reports of emergency presentations with pulmonary embolus, congestive heart failure, or superior vena cava syndrome. Among pediatric cancer patients, the reported frequency of clinically evident CVL-related thrombus during treatment ranges from 8% to 25%.^{3,4} Late effects of thrombosis have been described and include the development of superficial collateral veins, postphlebotic syndrome (pain, swelling, discoloration, and ulceration), and superior vena cava syndrome.² Little is known, however, about the persistence and late effects of CVL-related thrombi or occlusion in the growing population of childhood cancer survivors.

There are several potential explanations for this lack of data. It is possible that persistent thrombi/occlusion are extremely rare among childhood cancer survivors or occur only or primarily in those with specific predisposing features. Alternatively, follow-up experience in these patients may be inadequate for such complications to have become clinically evident. In an initial attempt to address these issues, we obtained computed tomography (CT)-based angiograms of the subclavian veins during routine follow-up imaging of patients who had CVLs placed during treatment for childhood malignancy and removed months to years before study.

From the Departments of *Hematology–Oncology, †Diagnostic Imaging, ‡Surgery, and §Biostatistics, St Jude Children's Research Hospital and the University of Memphis, Memphis, Tennessee.

Received for publication Jun 17, 1997; accepted Oct 17, 1997.

Reprint requests to (J.A.W.) Department of Hematology–Oncology, St Jude Children's Research Hospital, 332 N Lauderdale, Memphis, TN 38105.

PEDIATRICS (ISSN 0031 4005). Copyright © 1998 by the American Academy of Pediatrics.

METHODS

Patients

Children and adolescents treated for a malignancy at St Jude Children's Research Hospital were eligible for the study if they had completed therapy that included placement of a CVL, had not had a CVL in place for at least 2 months, and were scheduled for a routine follow-up CT scan requiring administration of intravenous contrast material. This study was approved by the hospital's Institutional Review Board, and signed informed consent was obtained from patients, parents, or guardians, as appropriate. Patients scheduled for follow-up visits over a 5-month period were asked to consider participation in this study. All of the patients and families we approached agreed to participate. Patient charts were reviewed to identify CVL-related complications and document the incidence of administration of hyperalimentation and urokinase. Parents were interviewed regarding family history of venous thrombosis or pulmonary emboli.

Imaging Studies

CT scans were obtained using a Siemens Somatom 400 Plus Scanner (Siemens, Iselin, NJ) after intravenous administration of nonionic contrast material. Contrast was administered via a peripheral vein in the arm ipsilateral to the site of the previous CVL (for patients who had bilateral CVLs, the side of contrast injection was chosen arbitrarily). Intravenous contrast was administered via a power injector at a dose of 2 mL/kg (maximum, 150 mL). Spiral volume acquisition was used to obtain 3-mm contiguous axial images from the chest apices through the right hilum. Images were filmed with mediastinal windows (window = 804; center = 204) in the axial plane. Using the angiography software program, three-dimensional reconstruction then was performed, with manual postprocessing by a pediatric radiologist (S.C.K.), and images chosen were filmed (window = 3000, center = 1120). The routine CT for follow-up of the primary malignancy followed immediately.

Outcome Measures

The primary measure was thrombosis/occlusion, defined as narrowing, obstruction, or filling defect involving the deep venous system, with or without the development of collateral veins. We used a group sequential design, as proposed by Fleming,⁵ to evaluate the incidence of thrombosis. This design incorporated rules to terminate the study when there was evidence that the true incidence of thrombosis/occlusion in this sample was <10% or >30%. Modification or discontinuation of the study was considered appropriate if the risk was extremely small; alternative approaches and prospective studies were planned if the probable incidence exceeded 30%.

RESULTS

We studied a total of 25 patients seen in the outpatient clinic for follow-up care between June 1996 and November 1996. Characteristics of these patients are summarized in Table 1. All but two of these patients were treated for solid tumors, the malignancies for which routine follow-up contrast-enhanced CT is most likely to be scheduled. These patients had received a variety of disease-specific protocol-based treatments. Chemotherapeutic agents used most often, in varying combinations, were vincristine, actinomycin-D, Adriamycin, cyclophosphamide, ifosfamide, cisplatin or carboplatin, etoposide, and 5-fluorouracil. None of the patients had received L-asparaginase. Only two patients had any family history of venous thromboses.

CVLs had been placed by the same group of surgeons at our center in 22 cases and by surgeons at other centers in the 3 remaining patients. Seven patients had more than one line placed (total = 17 lines in this subgroup). Of the total 35 lines inserted, 30 were on the side of the CT angiogram. Data summa-

TABLE 1. Patient Characteristics

	Number
Primary diagnosis	
Neuroblastoma/ganglioneuroblastoma	5
Ewing's family of tumors	5
Rhabdomyosarcoma	4
Germ cell tumors	4
Hepatoblastoma	3
Lymphoma/B-cell acute lymphocytic leukemia	2
Malignant nerve sheath tumor	1
Cellular blue nevus	1
Sex	
Male	18
Female	7
Race	
White	22
Black	2
Hispanic	1
Age at insertion of CVL (years)	
Median	4.1
Range	0.1–20.4

rized here relate to these 30 CVLs. Table 2 summarizes the use of CVLs in these patients. The lines were in place for periods ranging from 0.2 to 36 months (median, 7.4), and had been removed a median of 32.5 months previously (range, 2.3 to 121.8). Seventeen lines were placed in the right subclavian/cephalic vein and the rest in the left. All lines had been used for the delivery of chemotherapy and blood sampling. In addition, 9 patients had received hyperalimentation via CVL for periods ranging from 2 to 38 weeks (median, 12 weeks).

Four patients had required instillation of urokinase, 5 to 10 000 U for 2 to 4 hours, into the line (two patients on one occasion, one on two occasions, and one on three occasions). Another patient received urokinase and heparin therapy when she developed superior vena cava syndrome. Four patients had a history of CVL-related infection (two at the insertion site and two *Candida* line infections). Lines were removed in both patients with *Candida* infections. There were no other significant complications.

Thrombosis/occlusion involving the deep venous system was identified on CT angiograms in only 3 of the 25 patients studied (12%; 95% confidence interval, 4.5%–31%). Characteristics of these patients and pertinent CT findings are detailed in Table 3. In case 2, the positive findings are not surprising in retrospect. This patient developed superior vena cava

TABLE 2. CVL Characteristics

Duration of CVL placement (months)	
Median	7.4
Range	0.2–36
Time from catheter removal to CT angiography (months)	
Median	32.5
Range	2.3–121.8
Complications	
Infection	4
Urokinase instillations	4
TPN	
Number of patients	9
Duration (weeks)	
Median	12
Range	2–38

Fig 2. CT angiogram of the deep venous system of the left upper extremity. The image is oriented in the anteroposterior projection with mild caudal rotation. There is marked irregular narrowing of the left subclavian vein (arrow) with numerous venous collaterals around the left shoulder and to the vertebral plexus (arrow-heads).

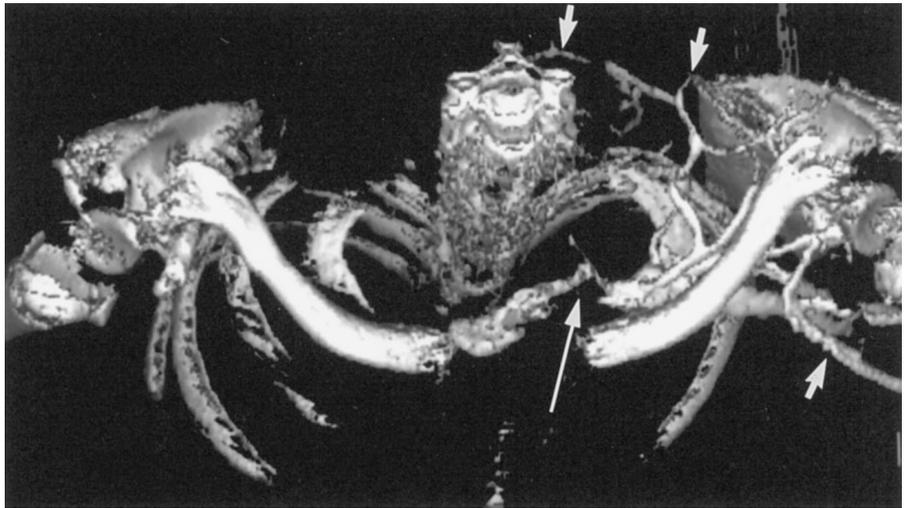

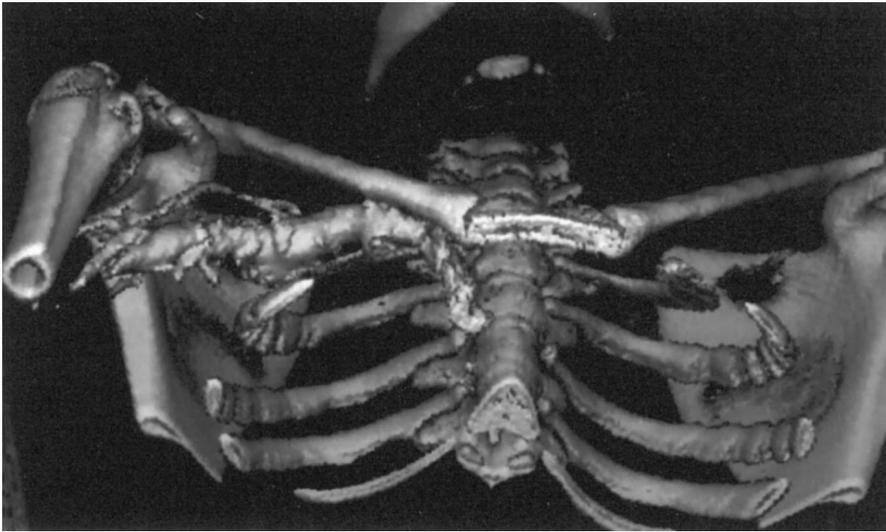

Fig 3. Normal CT angiogram of the right upper extremity depicted in the anteroposterior projection shows a smooth contour of the right subclavian and innominate veins with homogeneous opacification.

detect thrombosis and related anomalies. With this approach, we were able to study vascular anatomy during routine contrast-enhanced follow-up CT studies. Thus, patients were not exposed to additional risks in this preliminary screening study. Although fluoroscopic venography has long been considered the standard of venous imaging, there are studies validating CT angiography in the lower extremity. Baldt and associates compared conventional extremity venograms with CT venography in 52 patients and found that the sensitivity of CT venograms was 100%; specificity, 96%; positive predictive value, 91%; and negative predictive value 100%.¹¹ Our studies in the subclavian area are more difficult to image because of bony structures that obstruct some image data. However, there are advantages to the use of CT-based angiography. These include fewer cases of incomplete venous filling, the construction of three-dimensional images that provide multiplanar visualization, the ability to record and salvage studies that might have been lost in a fluoroscopic study, standardized technique leading to less operator-dependent parameters, and higher resolution. Potential disadvantages of CT venograms include inflow phenomena, which can mimic intraluminal filling de-

fects and suggest false-positive readings of DVT in certain situations. The amount of x-ray exposure with the two techniques is approximately equal. It should be noted that we used only unilateral injections, and additional thrombi might have been detected by bilateral injections and angiography for the 5 patients who had had bilateral CVLs. However, we did not feel we could justify an invasive procedure in asymptomatic children without additional baseline data.

Factors that predispose children to thrombosis include inherited prethrombotic disorders such as deficiencies of proteins C and S, or antithrombin III, and the factor V Leiden mutation; the lupus anticoagulant; infection; and trauma.^{2,12,13} Specific factors that predispose patients to the development of CVL-related thrombus have not been defined clearly. However, two studies of children¹⁴ or adults¹⁵ receiving long-term total parenteral nutrition (TPN) via CVL revealed a very high frequency of thrombosis on venograms. Most of these patients had gastrointestinal disorders and multiple line placements. All of the children studied required multiple instillations of urokinase. The adult study from 1978 is of interest in that catheters had been removed 0 to 453 days

before phlebography, which showed thrombosis without recanalization in 7 of 27 patients. These studies, combined with reports mentioned previously and clinical observation, suggest that patients requiring long-term TPN should be monitored for acute and late thrombotic complications. In our sample, only 9 patients had received TPN, for periods of 2 to 36 weeks. Notably, none of the 3 patients who had persistent thrombi received hyperalimentation. Other studies suggest that risk factors for thrombotic complications include the diagnosis of acute lymphocytic leukemia,⁸ (which represented only 8% of our sample), treatment with asparaginase,¹⁶ malposition of the catheter,¹⁷ or large catheter diameter.¹⁸

Prospective studies of large numbers of patients are necessary to determine the true incidence of both acute and, particularly, late complications of CVL-related thrombosis, predisposing conditions, and the potential role of prevention with anticoagulation or other therapies. Pediatricians caring for patients with a history of cancer and CVLs should be aware that these patients may have persistent occluded sites that could predispose them to recurrent thromboses or postphlebotic syndrome.

ACKNOWLEDGMENTS

This work was supported in part by grant CA 23944 from the National Cancer Institute (NCI), NCI Cancer Center support grant CA 21765, and the American Lebanese Syrian Associated Charities.

We thank Christy Wright for editorial consultation and Crystal Strickland for data collection.

REFERENCES

- Mirro J Jr, Rao BN, Stokes DC, et al. A prospective study of Hickman/Broviac catheters and implantable ports in pediatric oncology patients. *J Clin Oncol.* 1989;7:214-222
- Andrew M, David M, Adams M, et al. Venous thromboembolic complications (VTE) in children: first analyses of the Canadian Registry of VTE. *Blood.* 1994;83:1251-1257
- Dawson S, Pai MKR, Smith S, Rothney M, Ahmed K, Barr RD. Right atrial catheters in children with cancer: a decade of experience in the use of tunnelled, exteriorized devices at a single institution. *Am J Pediatr Hematol Oncol.* 1991;13:126-129
- Rao BN. Venous access in the management of malignant lymphoma. *Surg Oncol Clin North Am.* 1993;2:251-265
- Fleming TR. One-sample multiple testing procedure for phase II clinical trials. *Biometrics.* 1982;38:143-151
- Haire WD, Lynch TG, Lieberman RP, Edney JA. Duplex scans before subclavian vein catheterization predict unsuccessful catheter placement. *Arch Surg.* 1992;127:229-230
- Lokich JJ, Becker B. Subclavian vein thrombosis in patients treated with infusion chemotherapy for advanced malignancy. *Cancer.* 1983;52:1586-1589
- Korones DN, Buzzard CJ, Asselin BL, Harris JP. Right atrial thrombi in children with cancer and indwelling catheters. *J Pediatr.* 1996;128:841-846
- Petäjä J, Lundström U, Sairanen H, Marttinen E, Griffin JH. Central venous thrombosis after cardiac operations in children. *J Thorac Cardiovasc Surg.* 1996;112:883-889
- Tello R, Scholz E, Finn JP, Costello P. Subclavian vein thrombosis detected with spiral CT and three-dimensional reconstruction. *AJR Am J Roentgenol.* 1993;160:33-34
- Baldt MM, Zontsich T, Stümpflen A, et al. Deep venous thrombosis of the lower extremity: efficacy of spiral CT venography compared with conventional venography in diagnosis. *Radiology.* 1996;200:423-428
- Sifontes MT, Nuss R, Jacobson JL, Griffin JH, Manco-Johnson MJ. Thrombosis in otherwise well children with the factor V Leiden mutation. *J Pediatr.* 1996;128:342-348
- Nuss R, Hays T, Manco-Johnson M. Childhood thrombosis. *Pediatrics.* 1995;96:291-294
- Andrew M, Marzinotto V, Pencharz P, et al. A cross-sectional study of catheter-related thrombosis in children receiving total parenteral nutrition at home. *J Pediatr.* 1995;126:358-363
- Axelsson CK, Efsen F. Phlebography in long-term catheterization of the subclavian vein. *Scand J Gastroenterol.* 1978;13:933-938
- Mitchell LG, Sutor AH, Andrew M. Hemostasis in childhood acute lymphoblastic leukemia: coagulopathy induced by disease and treatment. *Semin Thromb Hemost.* 1995;21:390-401
- Puel V, Caudry M, Le Métayer P, et al. Superior vena cava thrombosis relates to catheter malposition in cancer chemotherapy given through implanted ports. *Cancer.* 1993;72:2248-2252
- Eastridge BJ, Lefor AT. Complications of indwelling venous access devices in cancer patients. *J Clin Oncol.* 1995;13:233-238

Late Vascular Occlusion of Central Lines in Pediatric Malignancies
Judith A. Wilimas, Melissa Hudson, Baskar Rao, Xiaolong Luo, Lennie Lott and Sue
C. Kaste
Pediatrics 1998;101:e7
DOI: 10.1542/peds.101.2.e7

Updated Information & Services

including high resolution figures, can be found at:
<http://pediatrics.aappublications.org/content/101/2/e7>

References

This article cites 17 articles, 4 of which you can access for free at:
<http://pediatrics.aappublications.org/content/101/2/e7#BIBL>

Subspecialty Collections

This article, along with others on similar topics, appears in the following collection(s):
Hematology/Oncology
http://www.aappublications.org/cgi/collection/hematology:oncology_sub
Cancer/Neoplastic
http://www.aappublications.org/cgi/collection/cancer:neoplastic_sub

Permissions & Licensing

Information about reproducing this article in parts (figures, tables) or in its entirety can be found online at:
<http://www.aappublications.org/site/misc/Permissions.xhtml>

Reprints

Information about ordering reprints can be found online:
<http://www.aappublications.org/site/misc/reprints.xhtml>

American Academy of Pediatrics

DEDICATED TO THE HEALTH OF ALL CHILDREN™



PEDIATRICS®

OFFICIAL JOURNAL OF THE AMERICAN ACADEMY OF PEDIATRICS

Late Vascular Occlusion of Central Lines in Pediatric Malignancies
Judith A. Wilimas, Melissa Hudson, Baskar Rao, Xiaolong Luo, Lennie Lott and Sue
C. Kaste

Pediatrics 1998;101:e7
DOI: 10.1542/peds.101.2.e7

The online version of this article, along with updated information and services, is
located on the World Wide Web at:

<http://pediatrics.aappublications.org/content/101/2/e7>

Pediatrics is the official journal of the American Academy of Pediatrics. A monthly publication, it has been published continuously since 1948. Pediatrics is owned, published, and trademarked by the American Academy of Pediatrics, 141 Northwest Point Boulevard, Elk Grove Village, Illinois, 60007. Copyright © 1998 by the American Academy of Pediatrics. All rights reserved. Print ISSN: 1073-0397.

American Academy of Pediatrics

DEDICATED TO THE HEALTH OF ALL CHILDREN™

